

Fig. 2A

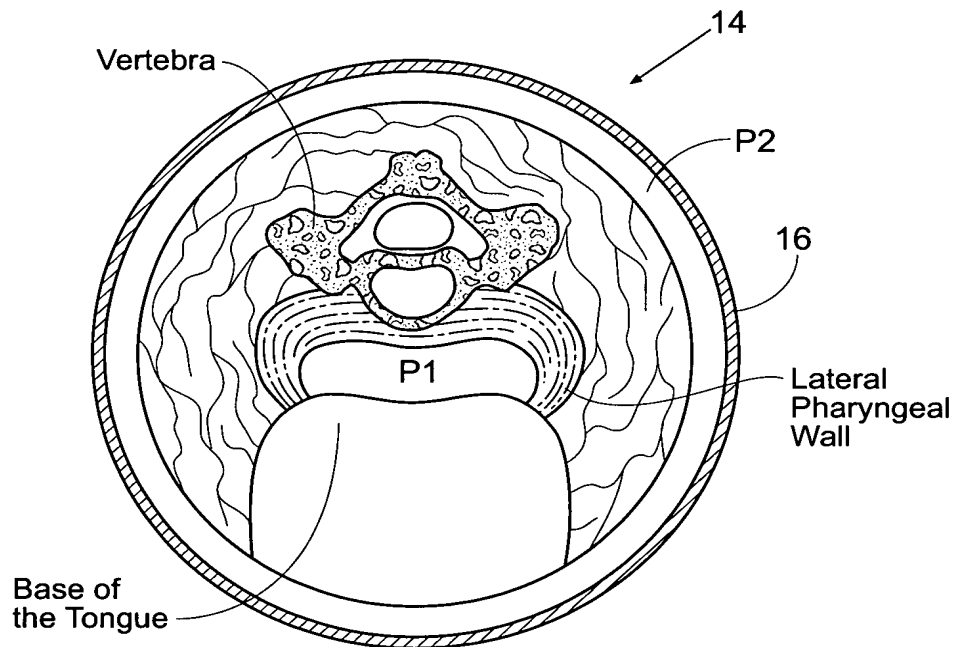

Fig. 2B

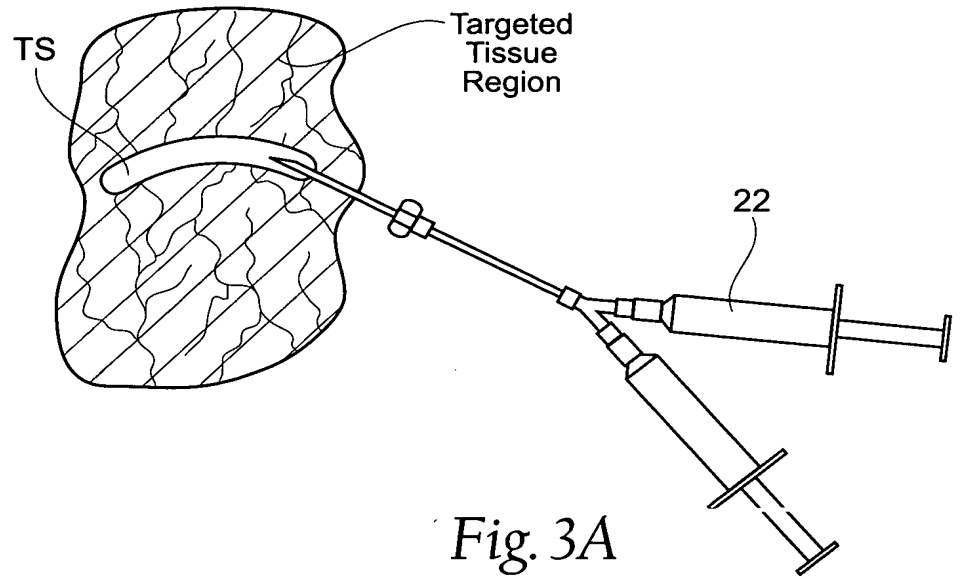

Fig. 3A

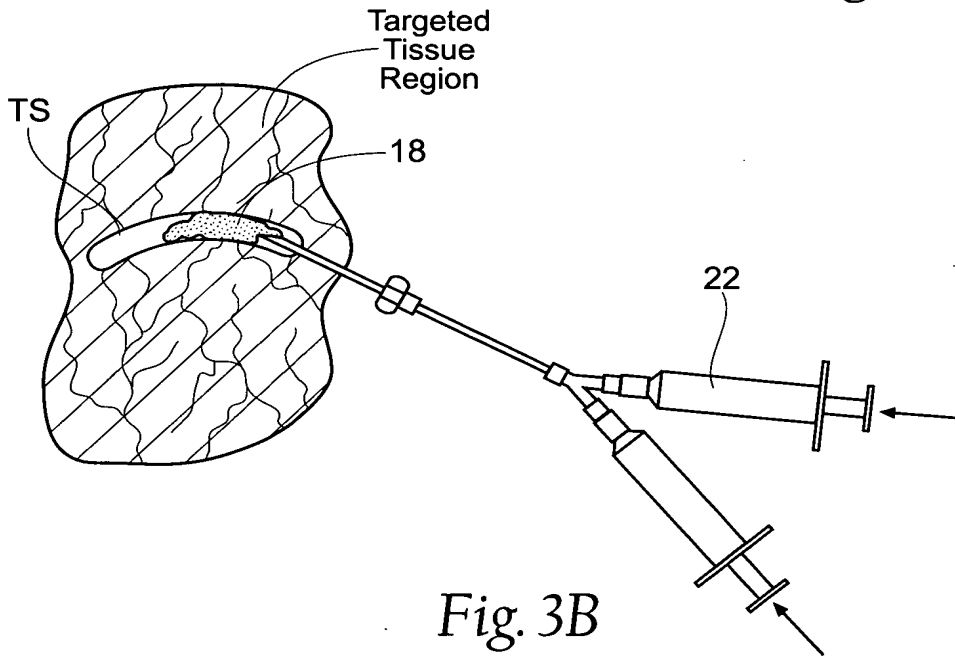

Fig. 3B

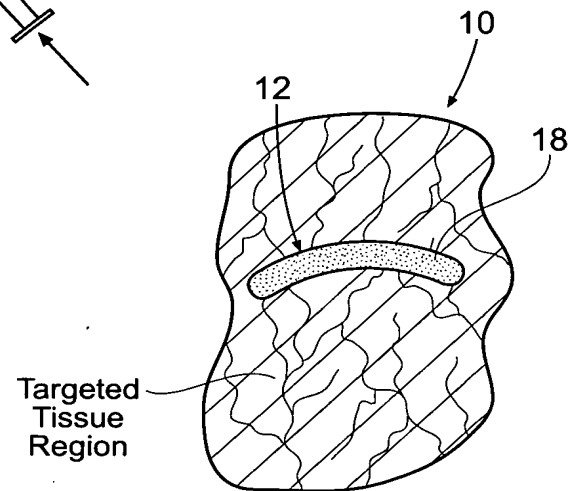

Fig. 3C

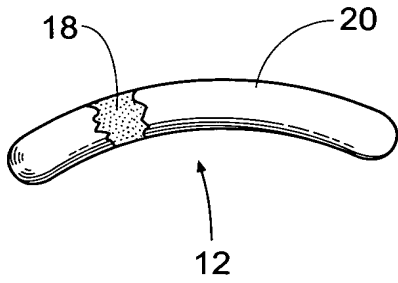

Fig. 4A

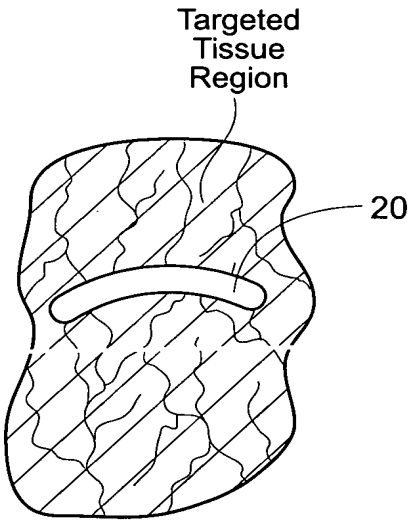

Fig. 4B

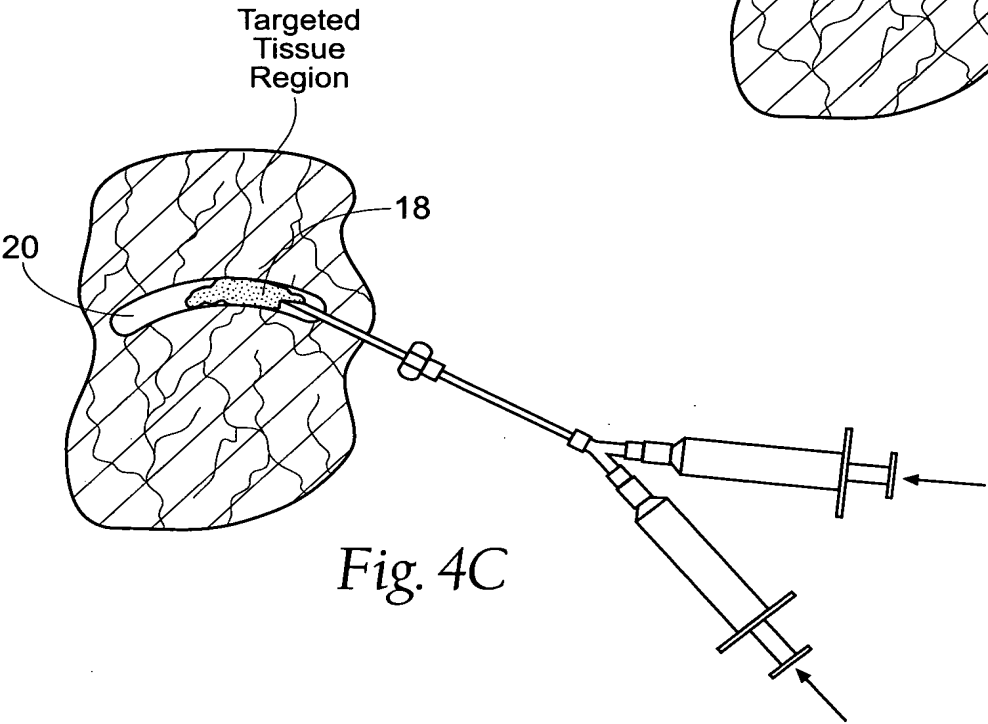

Fig. 4C

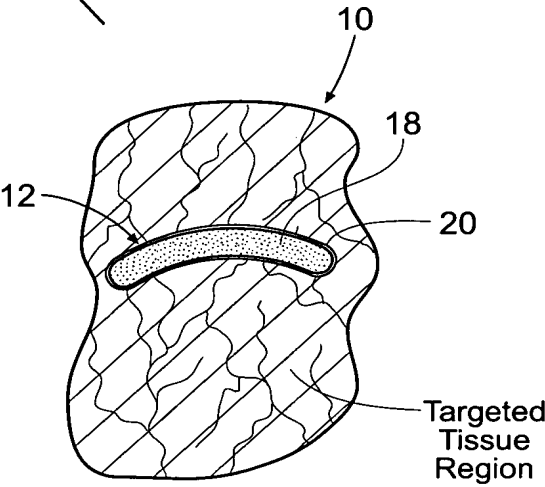

Fig. 4D







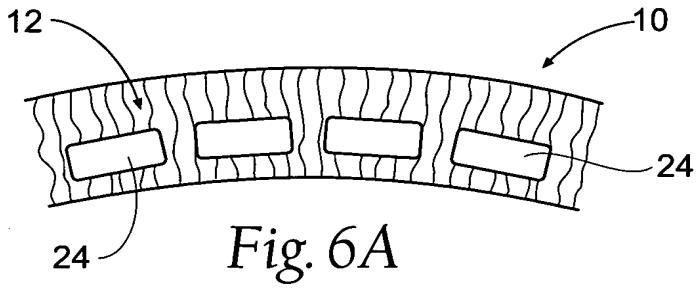

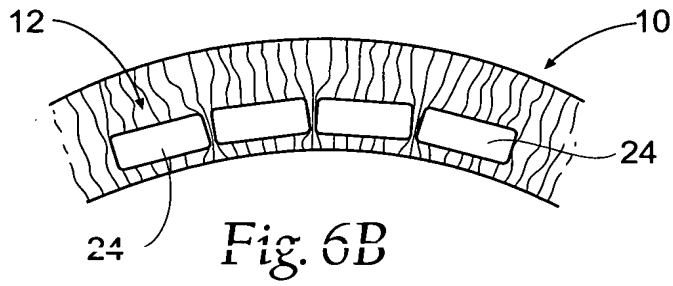

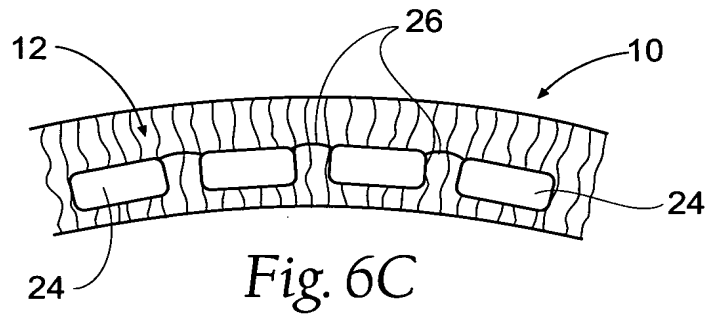

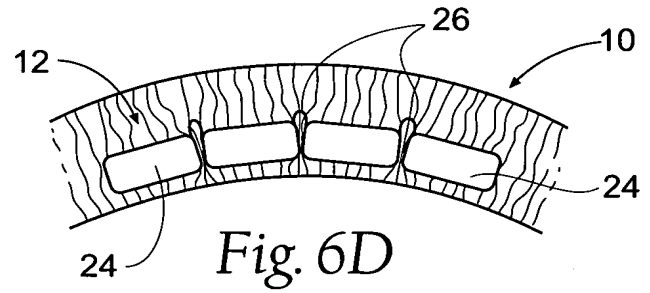

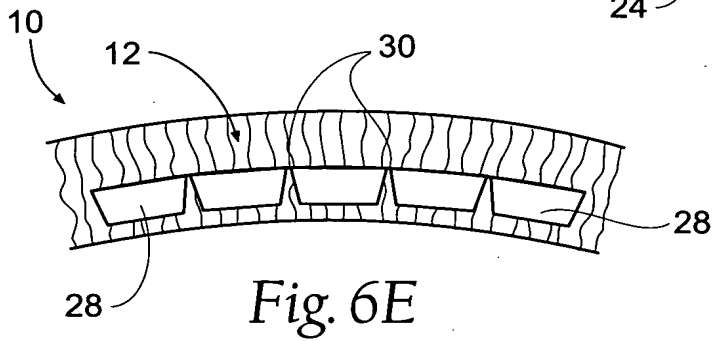

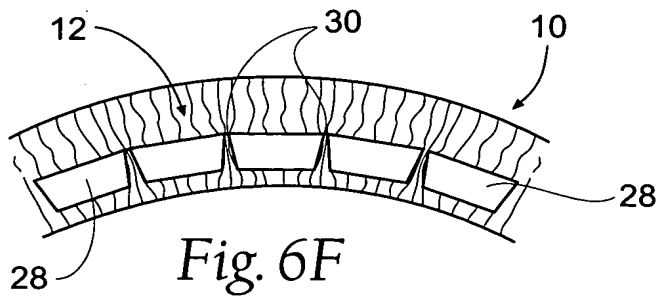

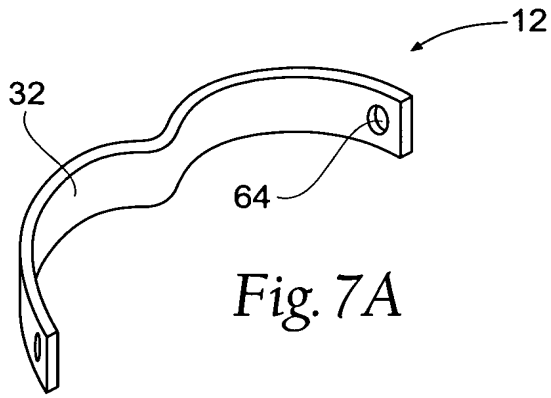

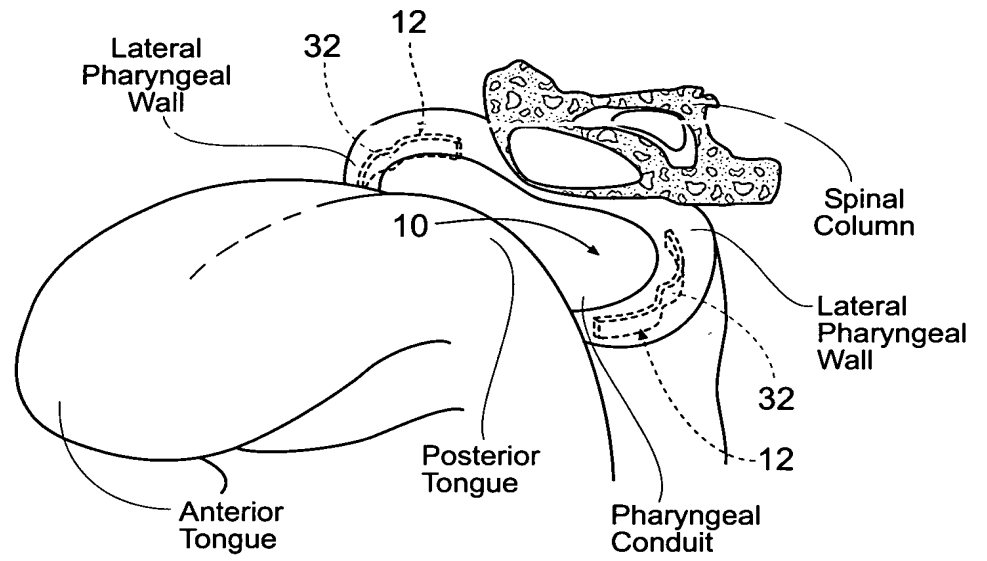

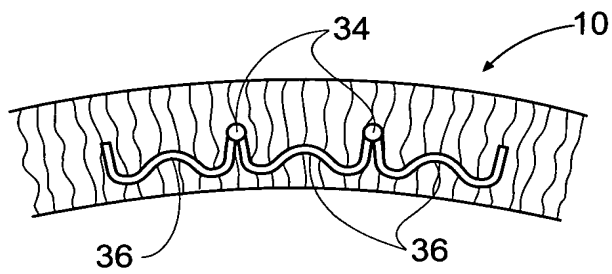

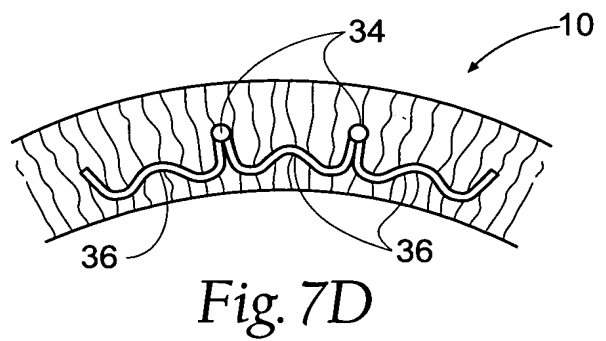

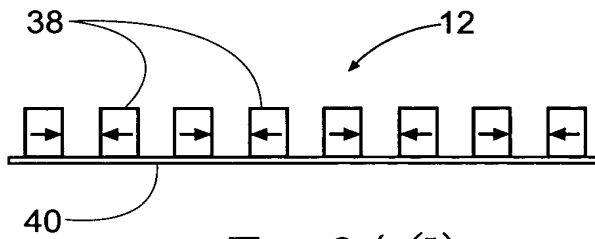

Fig. 8A(1)

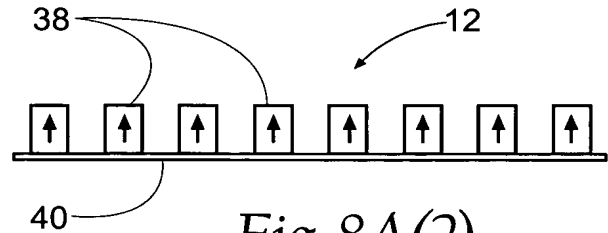

Fig. 8A(2)

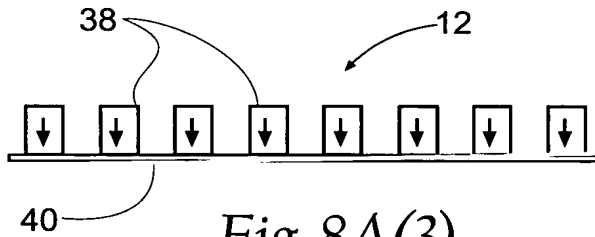

Fig. 8A(3)

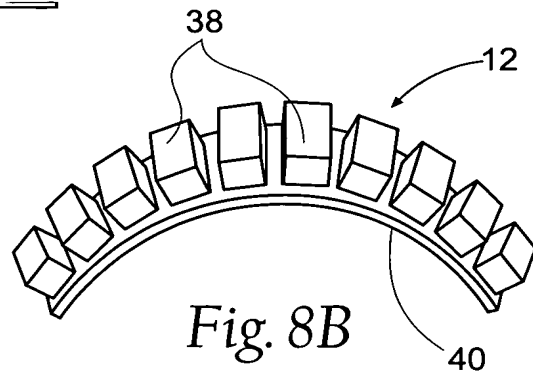

Fig. 8B

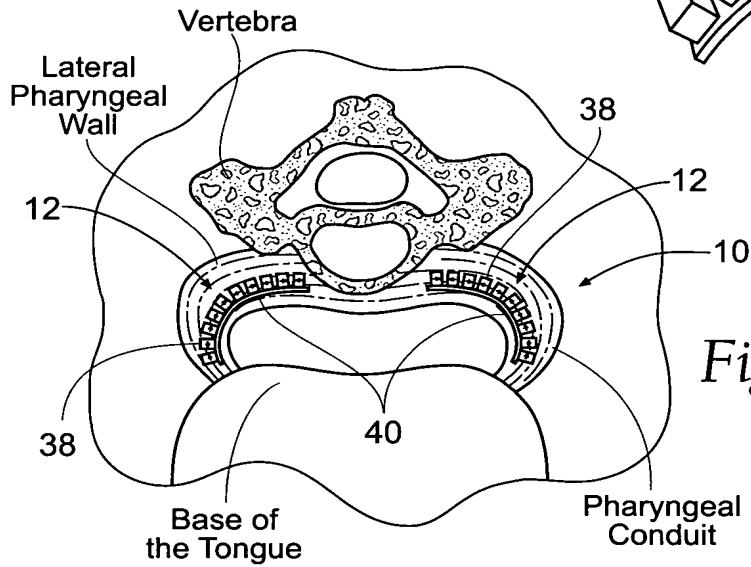

Fig. 8C

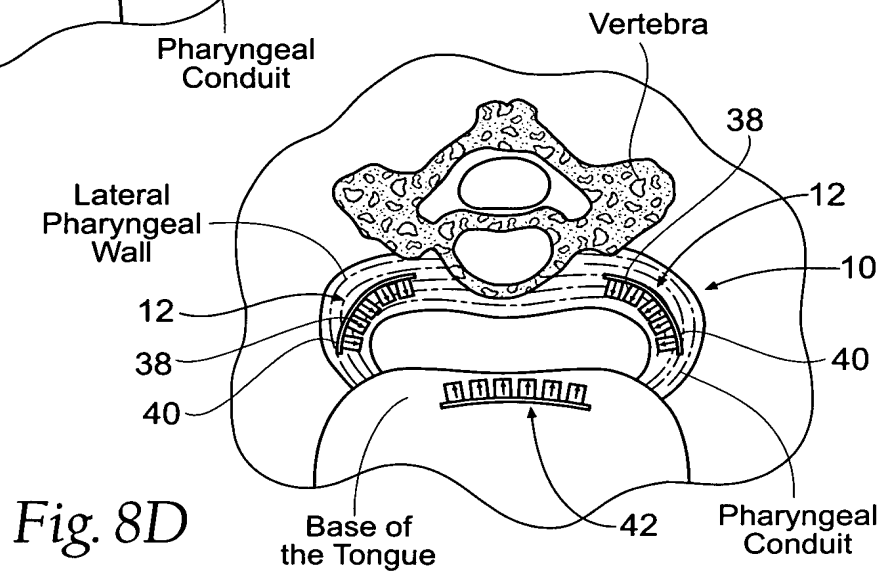

Fig. 8D



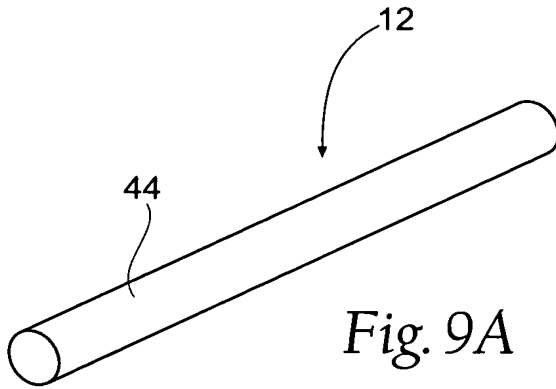

Fig. 9A

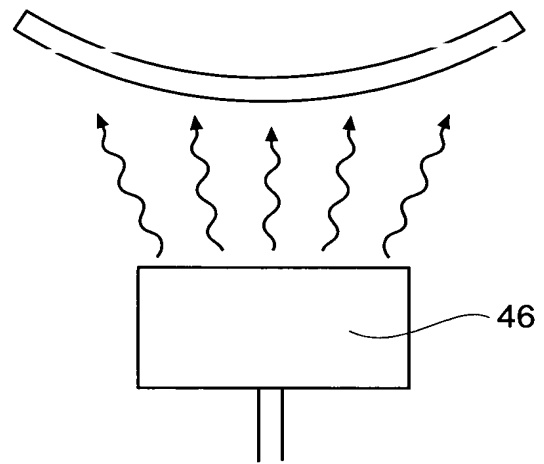

Fig. 9B

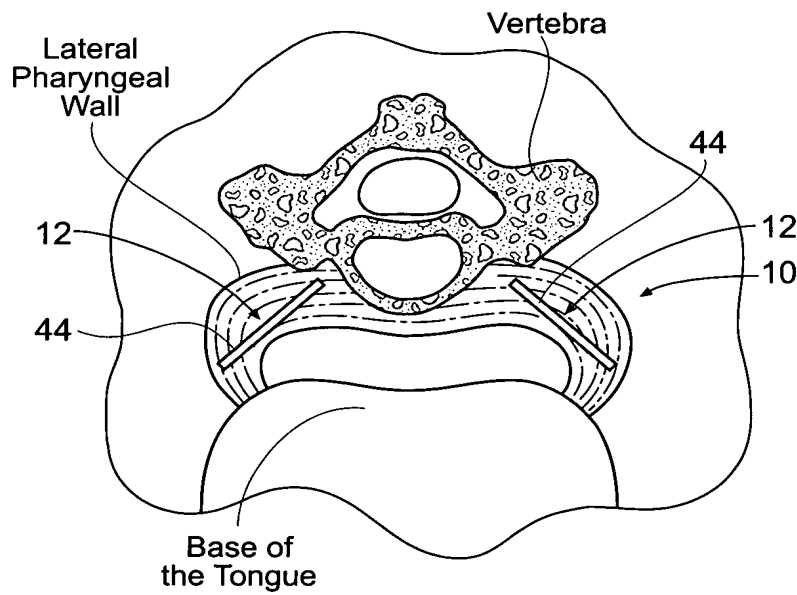

Fig. 10A



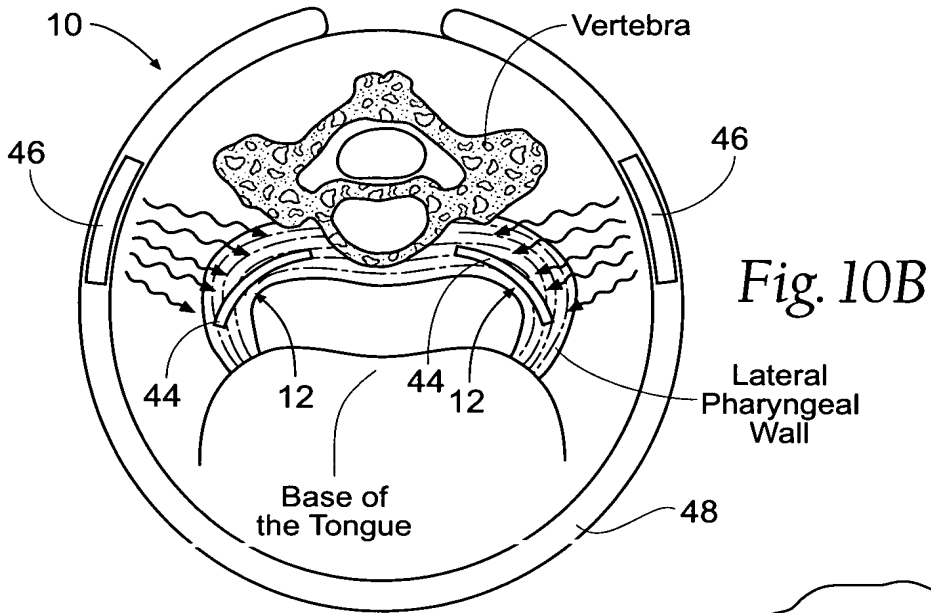

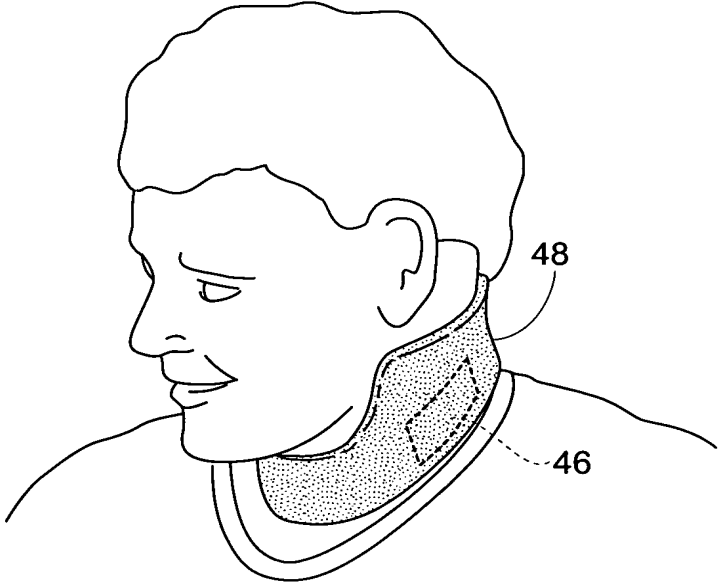

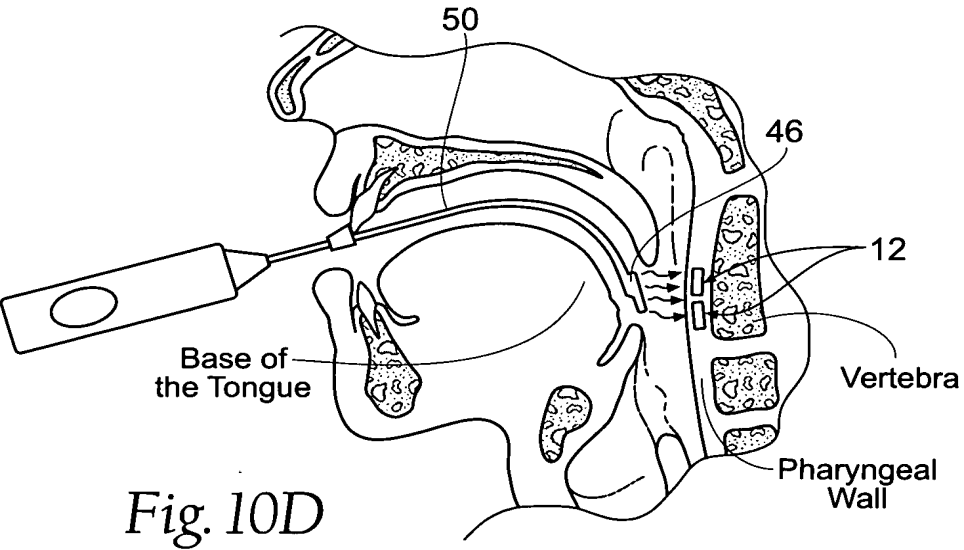

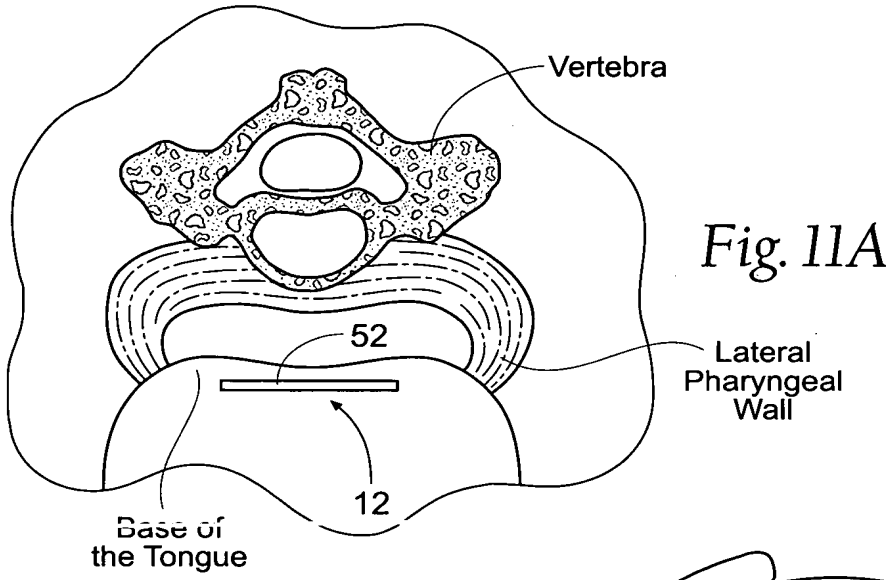

Fig. 11B



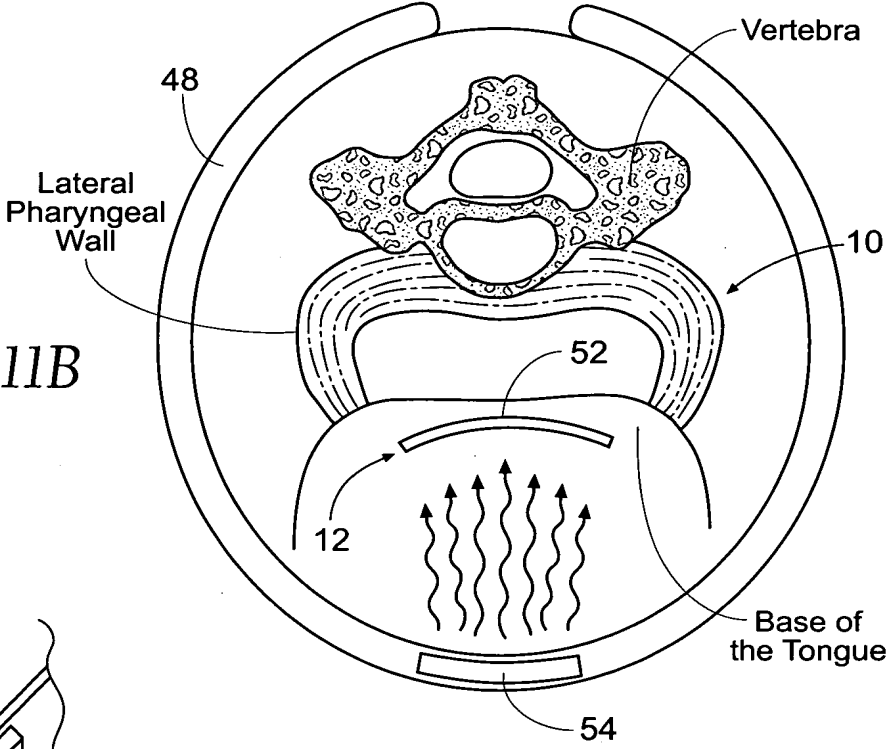

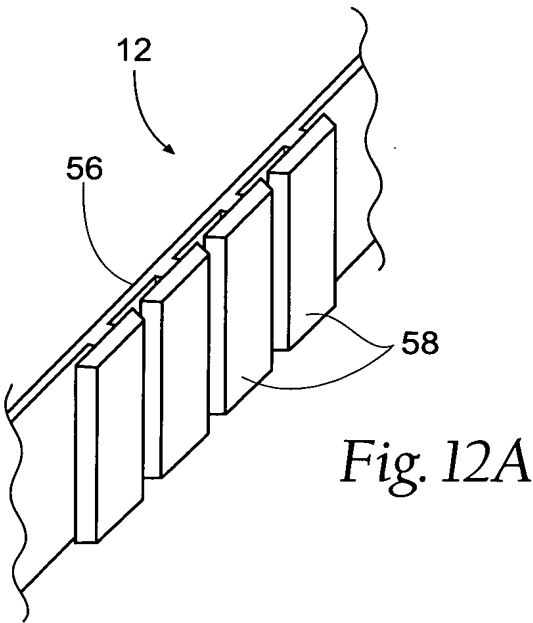

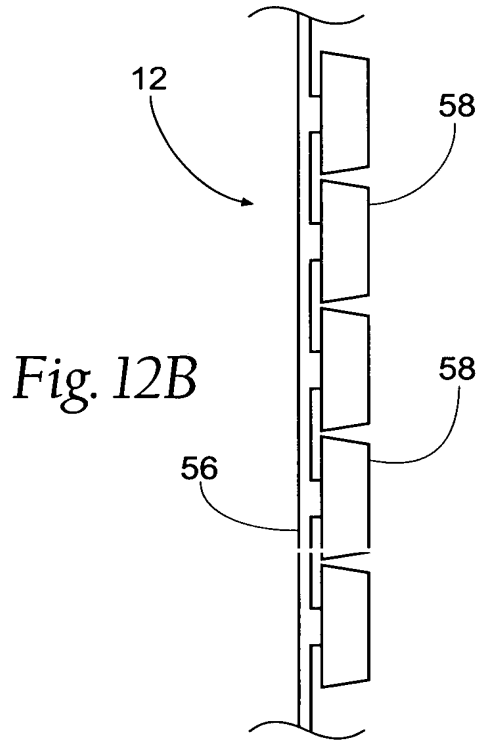

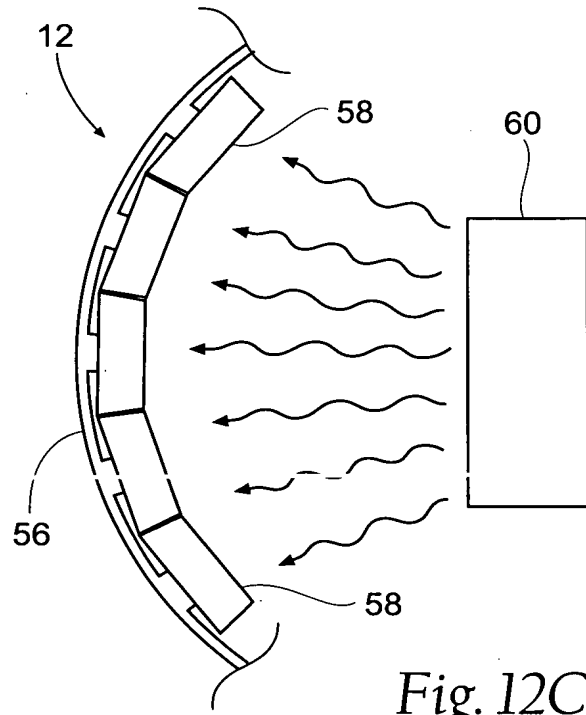

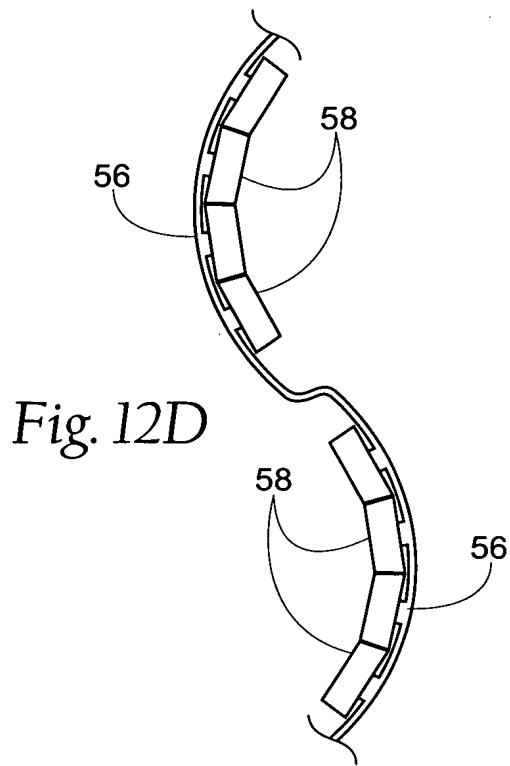

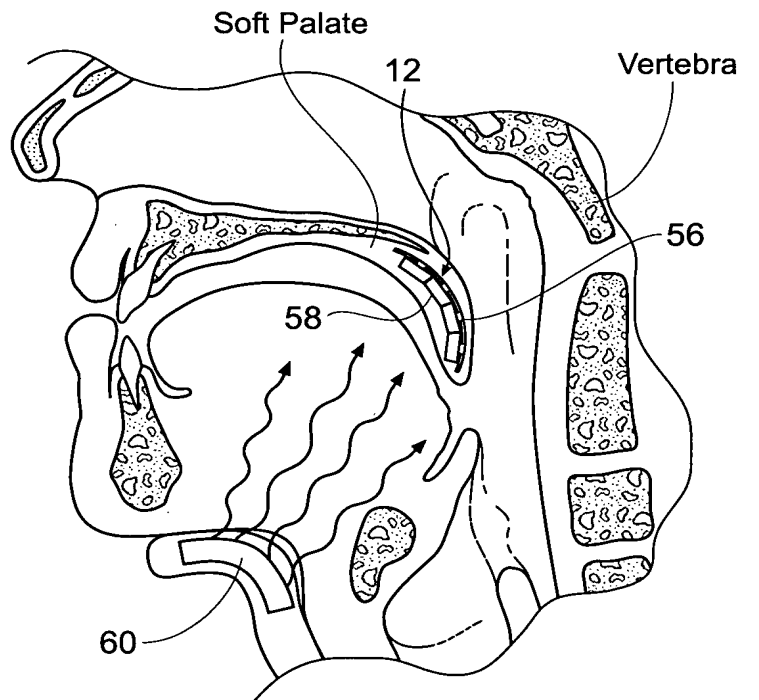

Fig. 12E

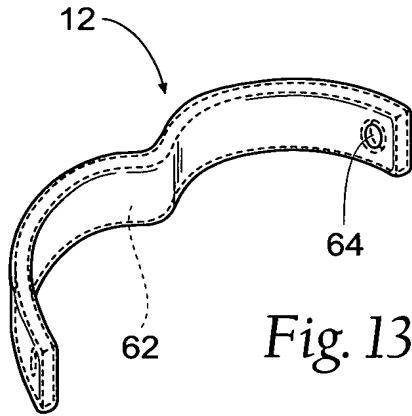

Fig. 14A

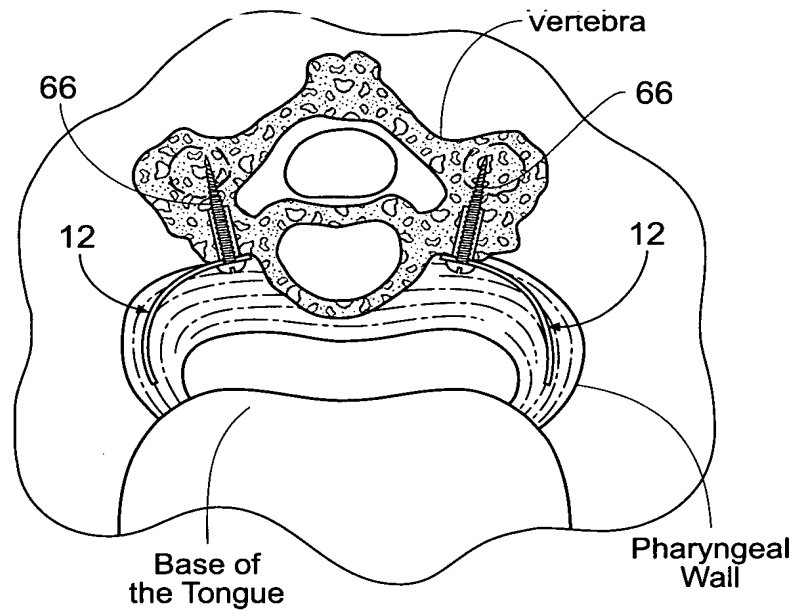

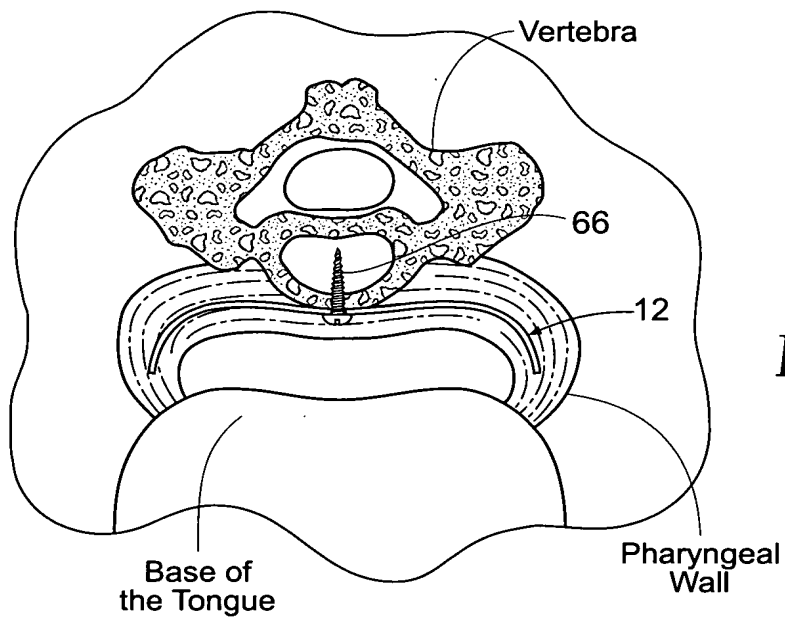

Fig. 14B

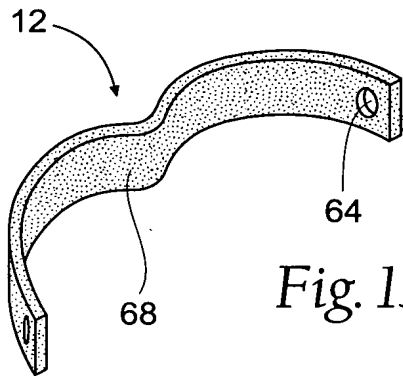

Fig. 15

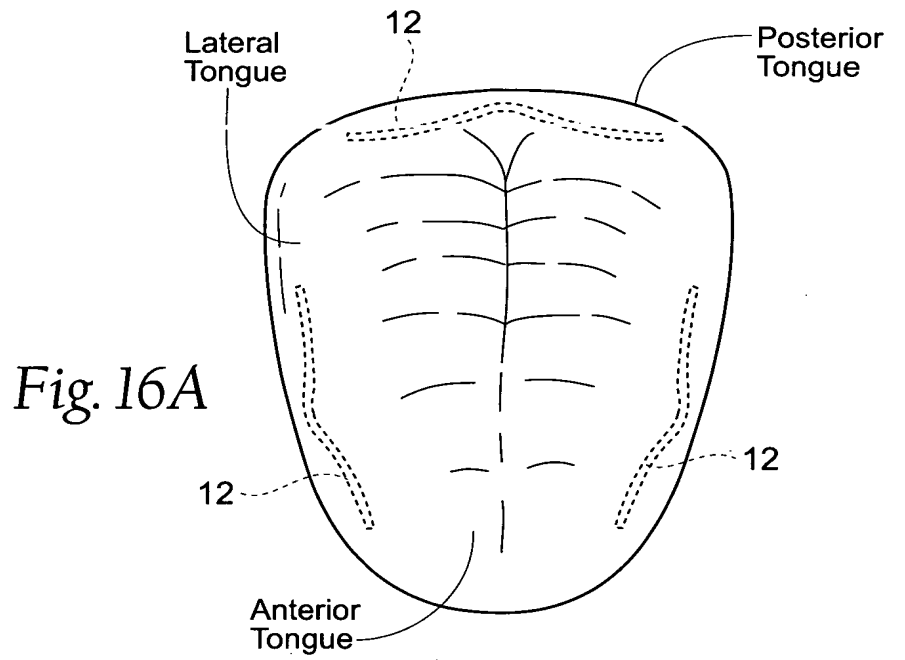

Fig. 16A

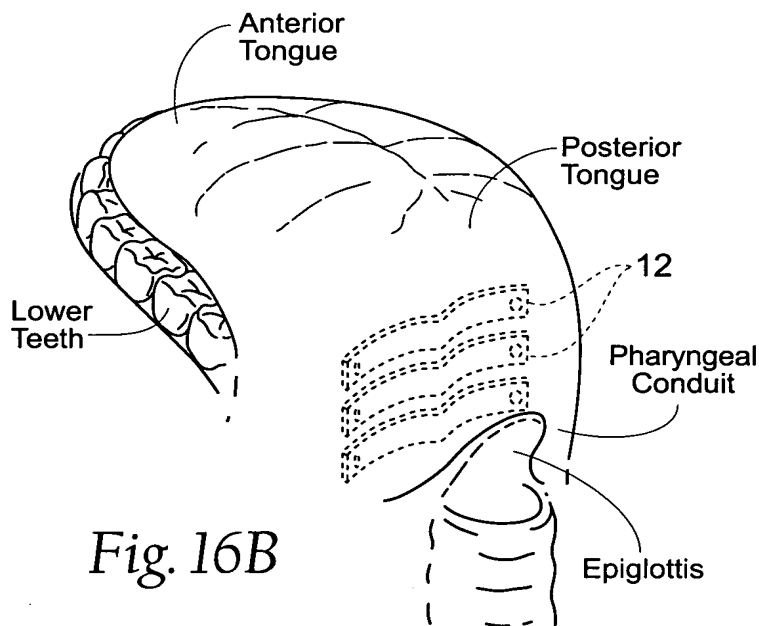

Fig. 16B

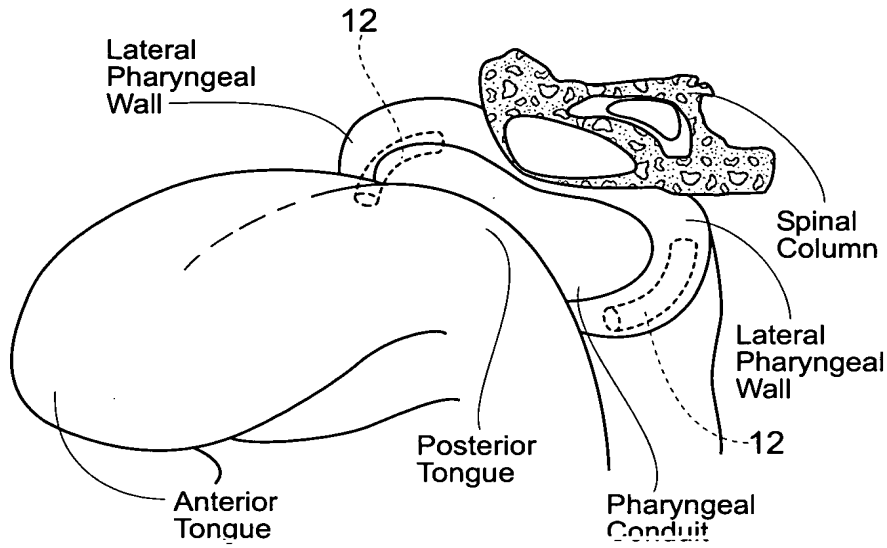

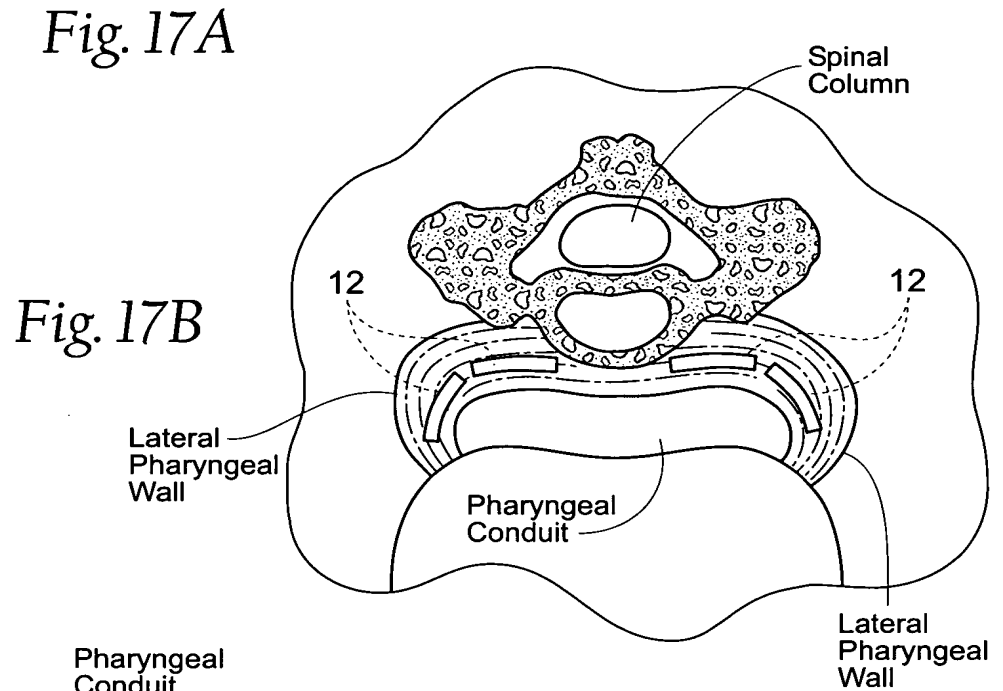

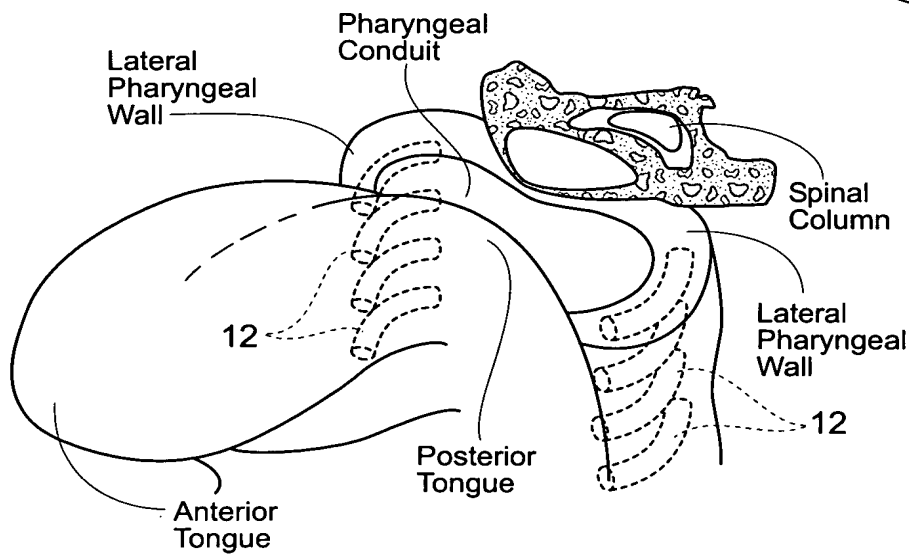

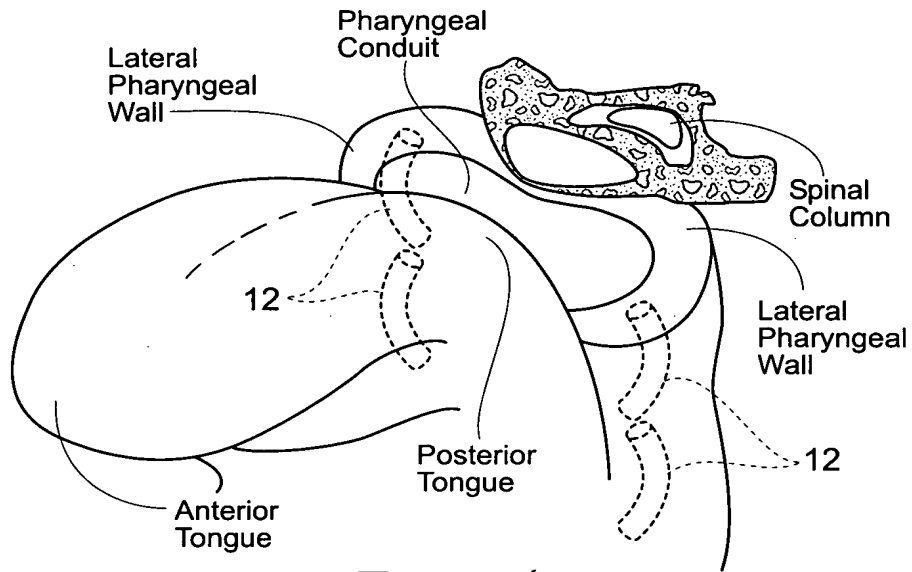

*Fig. 18A*



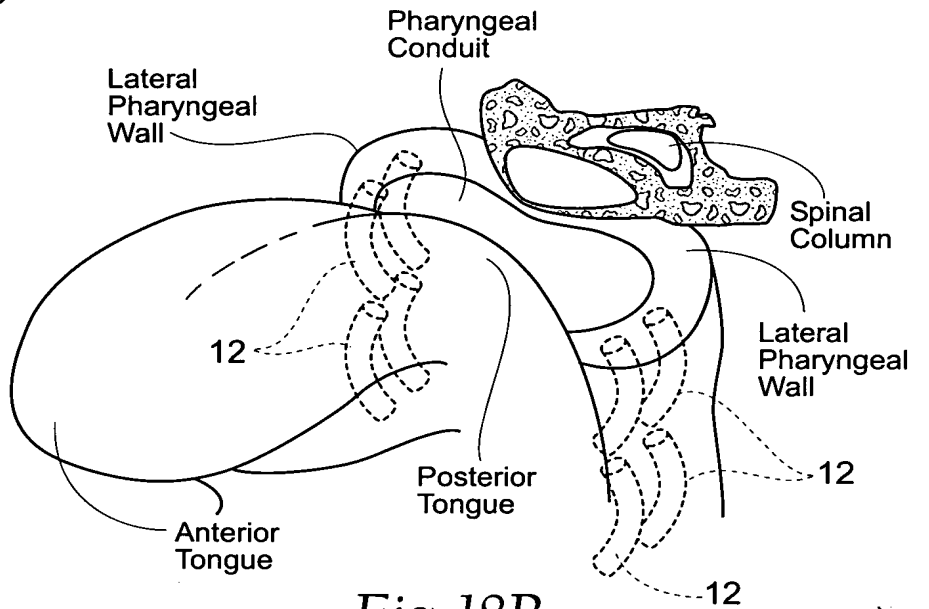

*Fig. 18B*



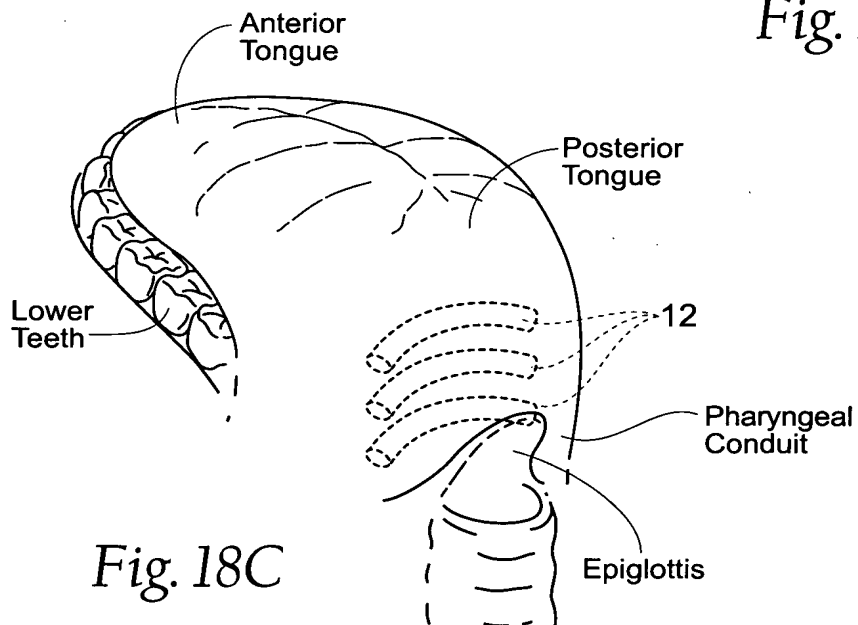

*Fig. 18C*



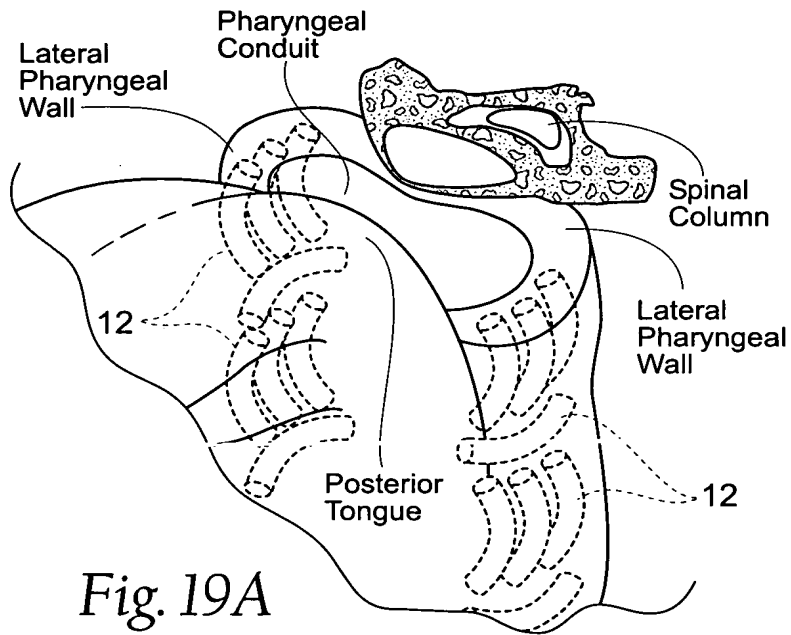

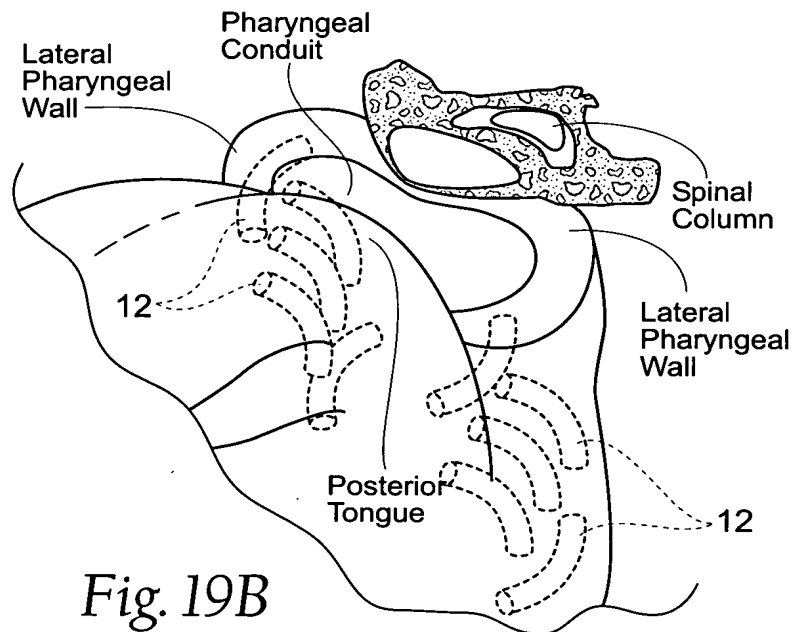

Fig. 20A

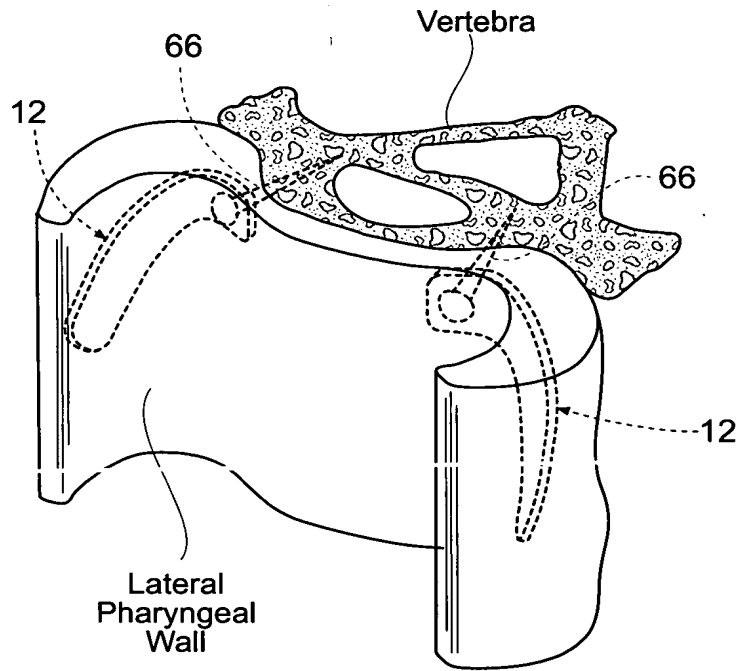

Fig. 20B





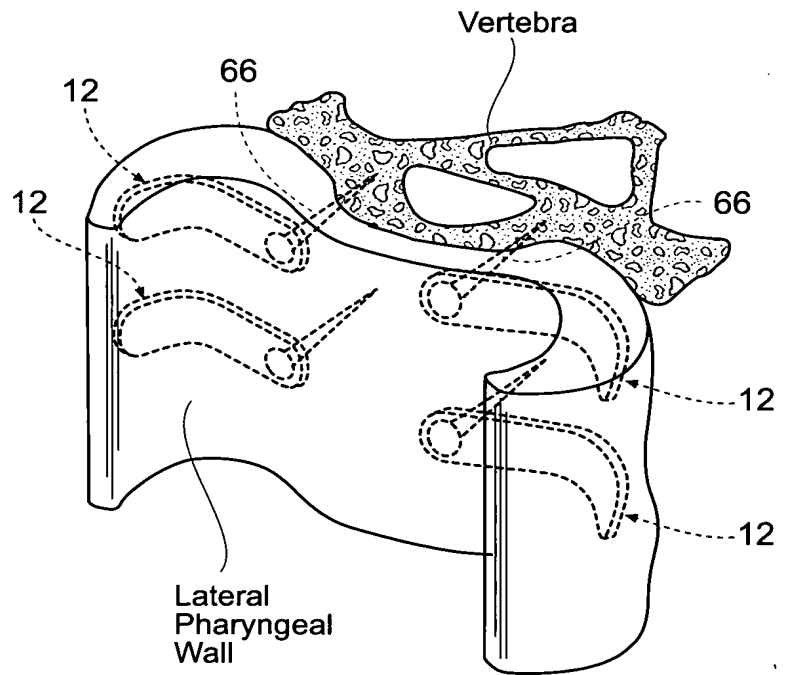

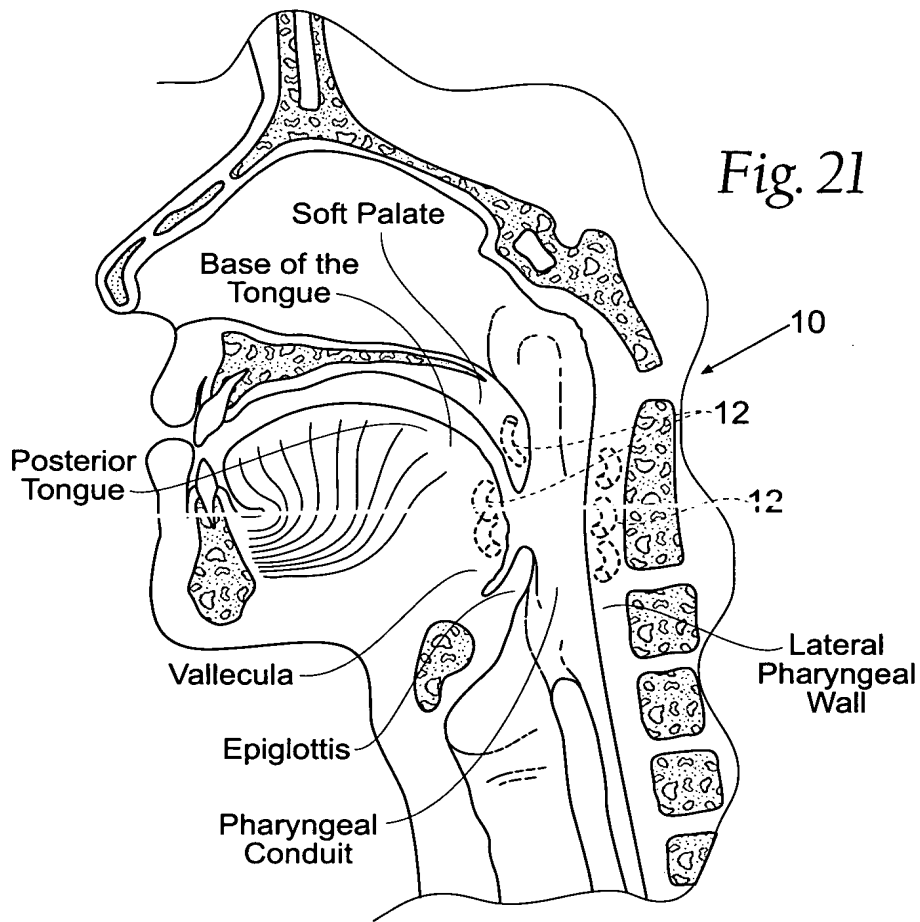

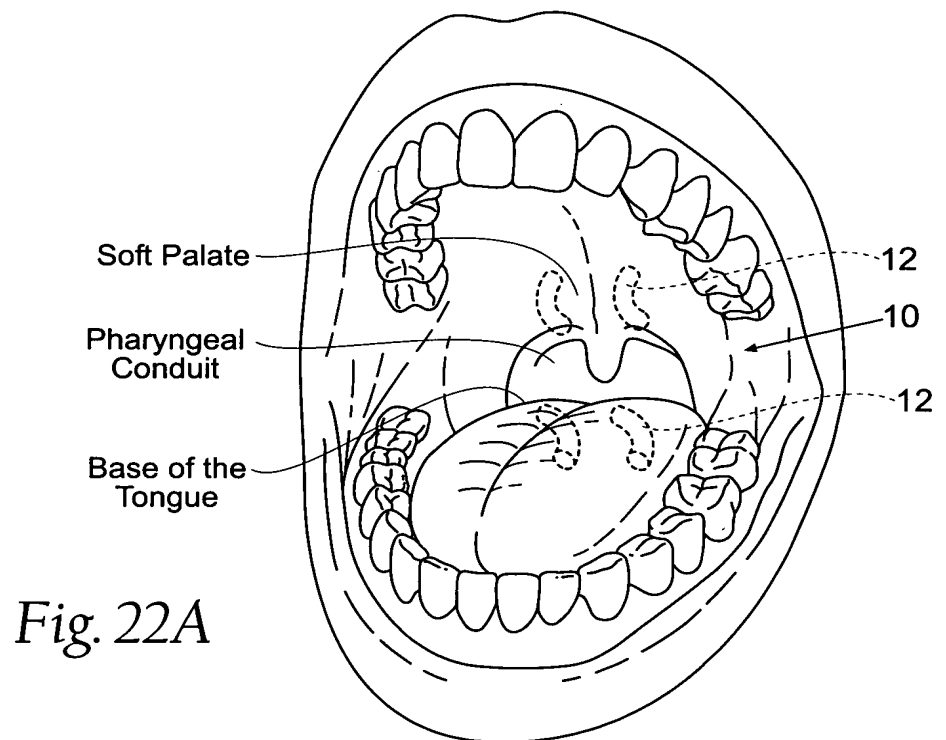

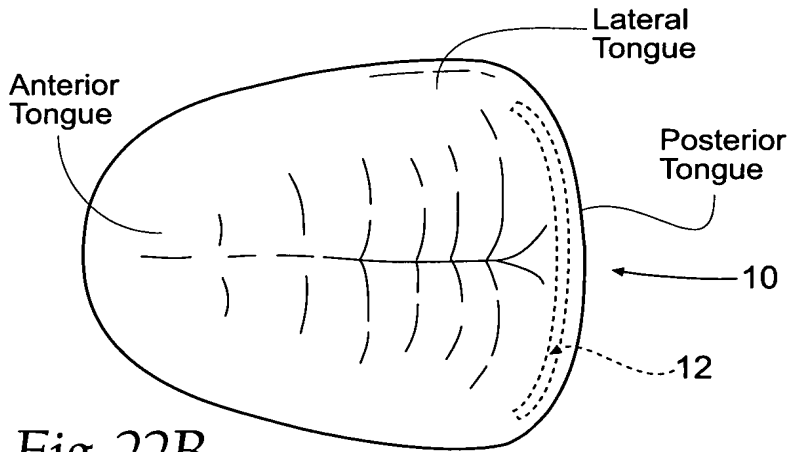

Fig. 22B

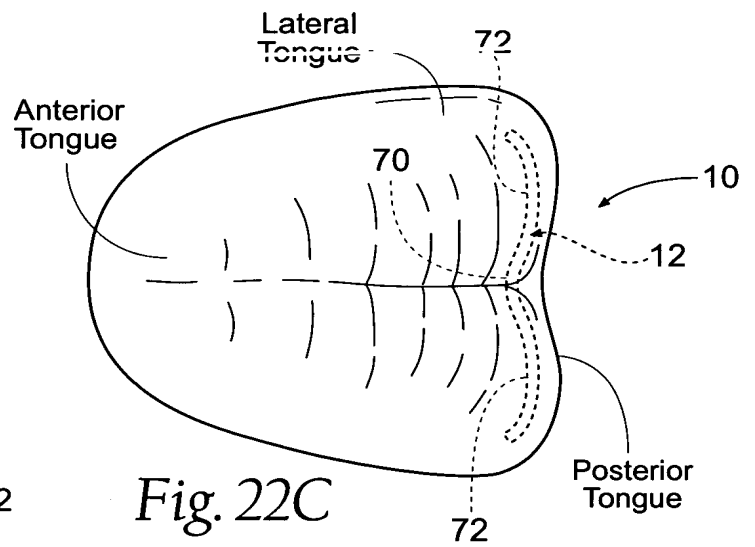

Fig. 22C

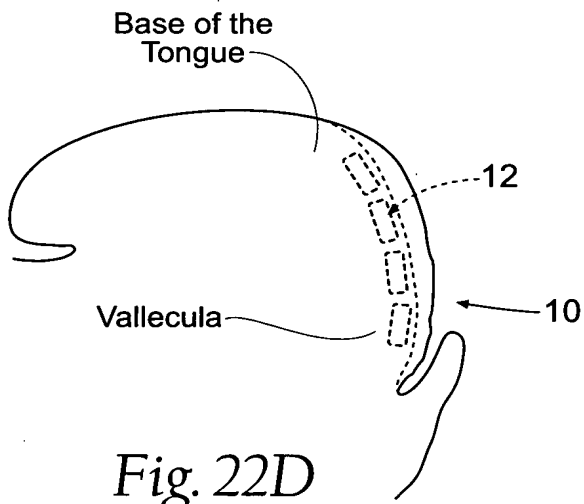

Fig. 22D

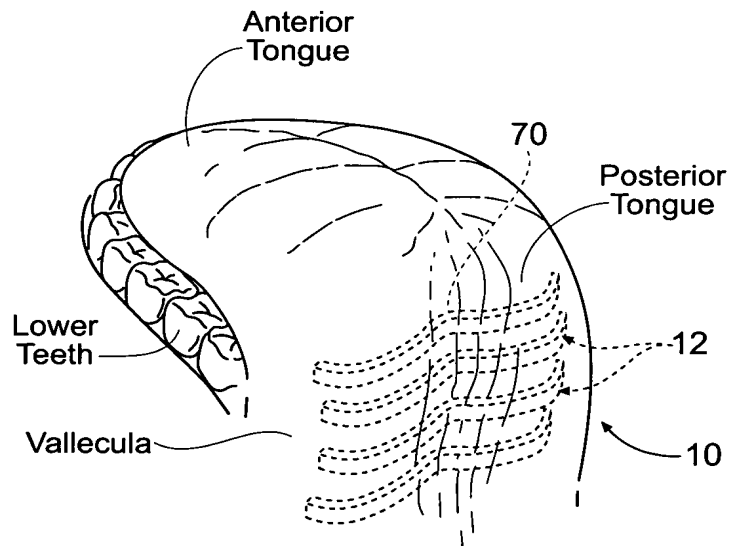

Fig. 22E

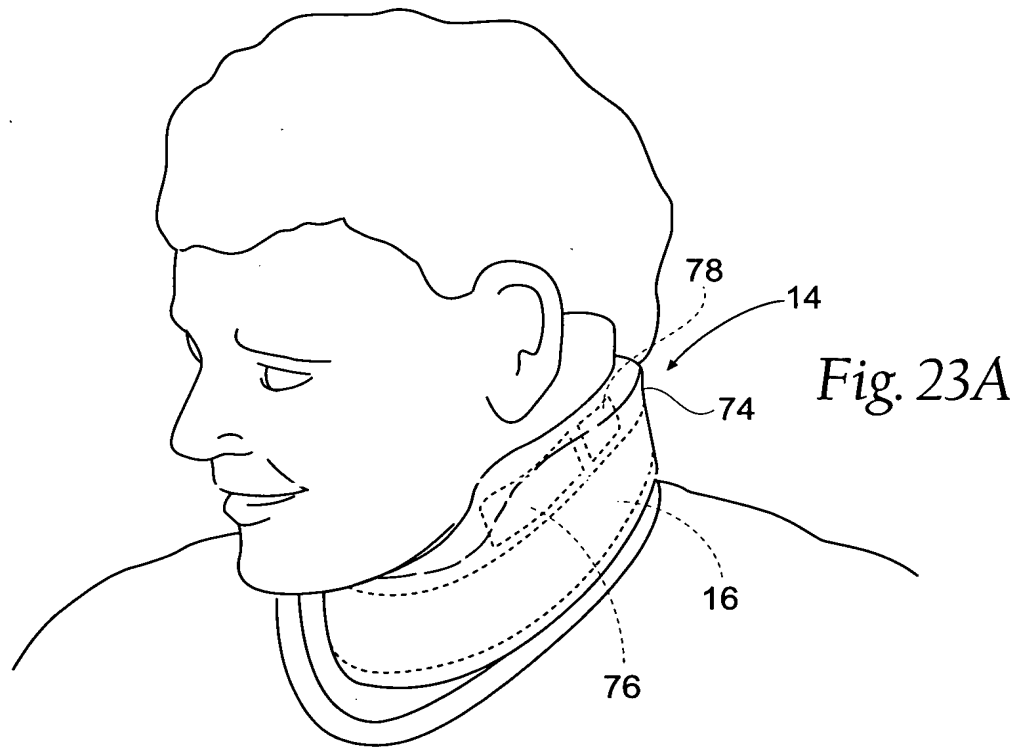

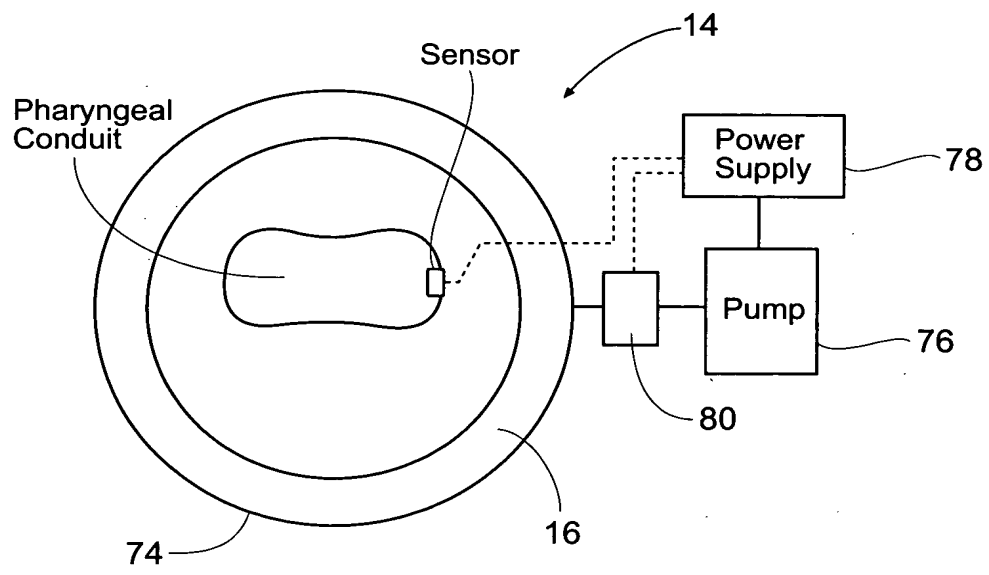

Fig. 23B

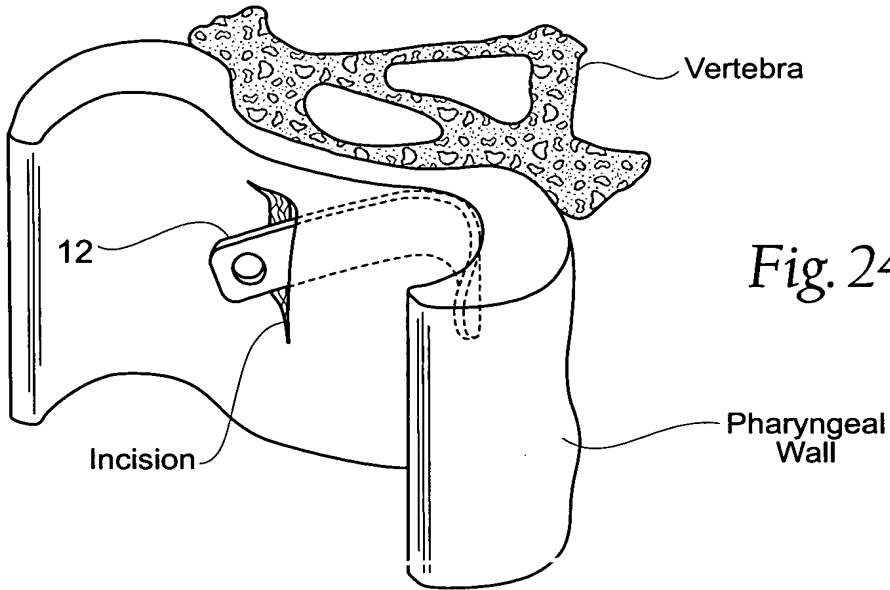

Fig. 24A

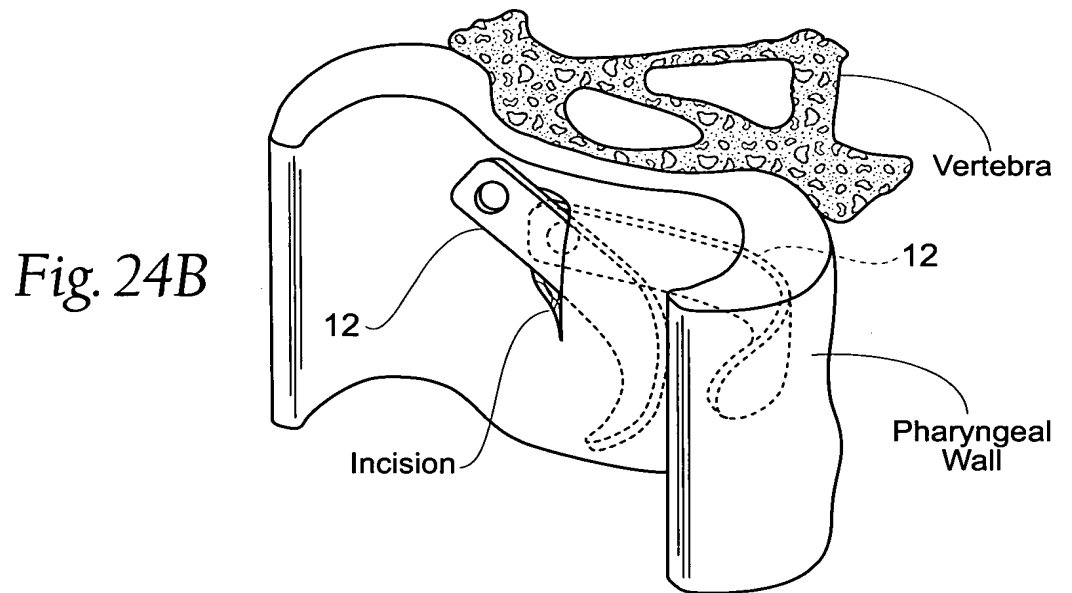

Fig. 24B

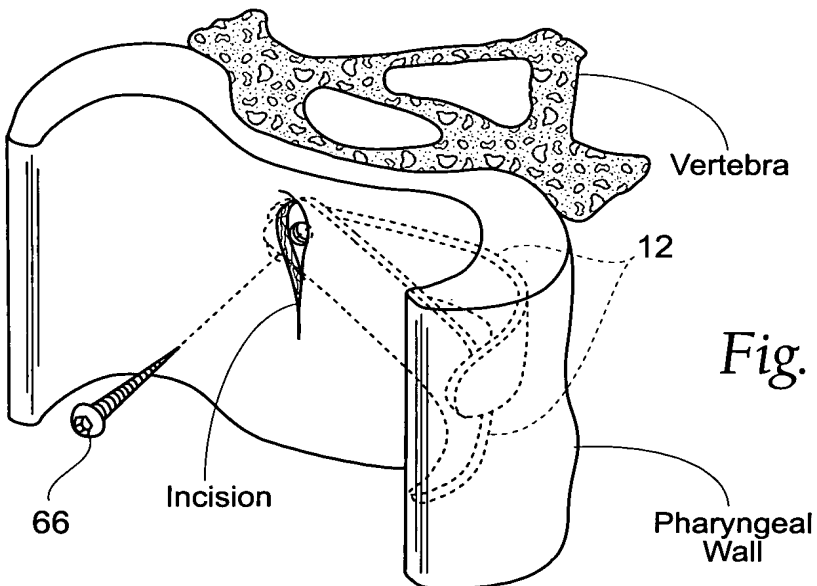

Fig. 24C